BANKA GATTAIAH 08/09/2021 15:57:54

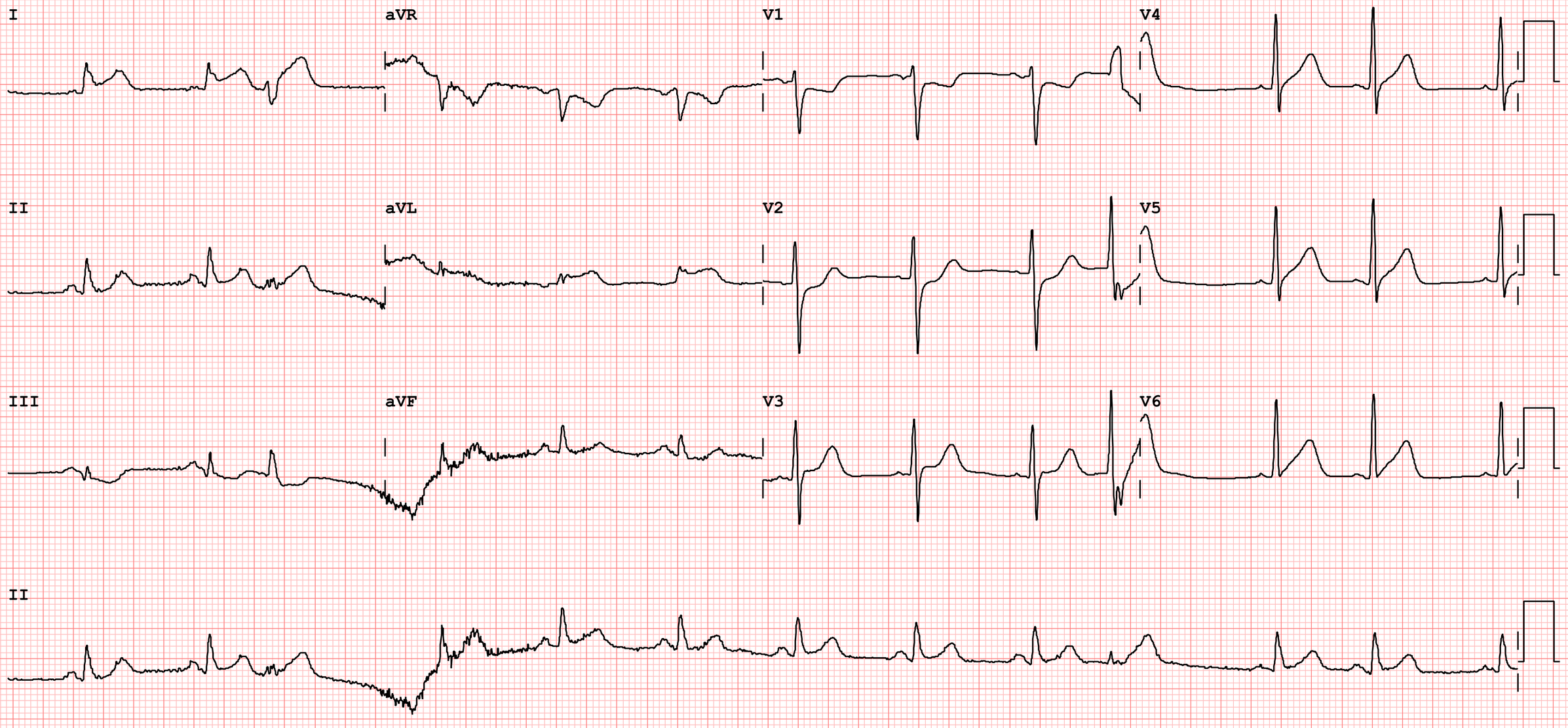
72 Years Male SRINIVASA HEART CENTRE,HNK,WGL.

Rate	78	. SINUS RHYTHM	normal P axis, V-rate 50- 99
RR	769	. MULTIPLE VENTRICULAR PREMATURE COMPLEXES	V complexes w/ short R-R intervls
PR	132	. LATERAL INFARCT, ACUTE (LAD)	ST >.10mV, V5 V6 I aVL
QRSD	98	. BORDERLINE ST ELEVATION, ANTERIOR LEADS	ST >0.15mV in V1-V4
QT	365		
QTcB	416		
QTcF	398		
--AXIS--			
P	78		
QRS	27		
T	9		

- ABNORMAL ECG -

>>> Acute MI <<<

12 Lead; Standard Placement Unconfirmed Diagnosis



Device: Speed: 25 mm/sec Limb: 10 mm/mV Chest: 10.0 mm/mV F 60~ 0.15-150 Hz 100B CL P?